Iranian Journal of Basic Medical Sciences

ijbms.mums.ac.ir

Nephroprotective effects of *Feijoa Sellowiana* leaves extract on renal injury induced by acute dose of ecstasy (MDMA) in mice

Mohammad Karami 1* , Faezeh Karimian Nokabadi 1 , Mohammad Ali Ebrahimzadeh 2 , Farshad Naghshvar 3

¹Department of Toxicopharmacology, School of Pharmacy, Mazandaran University of Medical Sciences, Sari, Iran

² Department of Chemistry, School of Pharmacy, Mazandaran University of Medical Sciences, Sari, Iran

³ Department of Pathology, School of Medicine, Mazandaran University of Medical Sciences, Sari, Iran

ARTICLE INFO	ABSTRACT			
<i>Article type:</i> Short communication	 <i>Objective(s):</i> Because of the high total phenolic contents of <i>Feijoa sellowiana</i>, its nephroprotective effect was determined in 3,4-methylene dioxymethamphetamine (MDMA) treated mice. <i>Materials and Methods:</i> Animals received 10, 20 and 40 mg/kg doses of aqueous or methanol 			
<i>Article history:</i> Received: Feb 22, 2013 Accepted: Aug 23, 2013	extract of <i>F. sellowiana</i> leaves, intra-peritoneally. After one hour, an acute administration of MDMA (20 mg/kg, IP) was injected. Nephroprotective effect was assayed by determination of serum creatinine, serum urea and kidney glutathione level. Histopathological study was also used. Results: Both extracts at 40 mg/kg resulted in a significant reversal in the raised serum creatinine			
<i>Keywords:</i> <i>Ecstasy</i> <i>Feijoa sellowiana</i> Kidney glutathione MDMA Nephrotoxicity	levels (<i>P</i> <0.05). Not statistically significant was observed in effect of two extracts (<i>P</i> >0.05). A decrease in urea/ creatinine ratio was observed following aqueous extract treatment. Methanolic extract showed higher activity in increasing kidney glutathione (<i>P</i> <0.001 compared to MDMA group). Methanol extract showed higher protective activity in histopathology study. <i>Conclusion: F. sellowiana</i> extract resulted in a markedly decrease in the nephrotoxicity of MDMA in mice.			

Please cite this paper as:

Karami M, Karimian Nokabadi F, Ebrahimzadeh MA, Naghshvar F. Nephroprotective effects of *Feijoa Sellowiana* leaves extract on renal injury induced by acute dose of ecstasy (MDMA) in mice. Iran J Basic Med Sci; 2014; 17:69-72.

Introduction

Feijoa sellowiana (Myrtaceae) is an evergreen bush which is widely spread in the southern part of Iran. Due to its easy adaptability in subtropical regions, nowadays it is being extensively cultivated in many countries and also in Iran, where its fruit is widelv popular. Although the chemical composition of F. sellowiana has been clearly reported, pharmacological studies of its constituents have barely been done (1). It showed potent antimicrobial and antifungal activity and a sensible activity against Helicobacter pylori (2, 3). Also anticancer activities of the full F. sellowiana extract have been reported (3). Limited information is available concerning application of F. sellowiana antioxidant activity (4). Moreover, antioxidant activities of aqueous extract on oxidative burst of human whole blood phagocytes have been reported (5). 3,4methylenedioxymethamphetamine (MDMA, ecstasy) is a ring-substituted amphetamine derivative. It has also attracted a great deal of media attention in recent years due to its widespread abuse as a recreational drug by young people (6). Clinical evidence has shown that the kidney is a target for MDMA toxicity. In this sense, MDMA is metabolized by cytochromes P_{450} 2D, 2B and 3A and reactive metabolites are readily oxidized to the corresponding o-qiuinones and to the reactive oxygen species (6). Recently, hepatoprotective activity of F. sellowiana against MDMA-induced liver injury in mice has been reported by our group (7). Because of the high antioxidant activity of F. sellowiana and its high phenolic and flavonoids contents (4), nephroprotective effect of aqueous and methanolic extracts of F. sellowiana leaves was examined against MDMA treated mice.

Materials and Methods

Animals

Male albino mice weighing 25-30 g were used for all experiments. They were housed in standard mice cages in a room with a 12 hr light-dark cycle at $22 \pm 2^{\circ}$ C, and free access to food and water. The animals were adapted to the condition 7 days prior to the

^{*}Corresponding author: Mohammad Karami. Department of Toxicopharmacology, School of Pharmacy, Mazandaran University of Medical Sciences, Sari, Iran. Tel: +98-151-3543081-3; Fax: +98-151-3543084; email: toxkarami@gmail.com



Table 1. Biochemical analyses of the kidney glutathione and serum samples treated by aqueous and methanolic extracts of Feijoa sellowiana leaves

Groups	Dose	Kidney glutathione	Serum creatinine	Serum urea	Urea / Creatinine
	(mg/ kg, IP)	(µmol/g)	(mg/dl)	(mg/dl)	ratio
Control group	-	22.08	1.17	20.04	17.13
MDMA treated	20	6.46 ^c	2.09 ^c	49.19 ^c	23.53 ^c
Aqueous extract	10	6.70 c	2.03 cns	40.13 cf	19.77 ^{be}
Aqueous extract	20	9.50 ce	1.98 ^{cns}	37.86 cf	19.12 ^{af}
Aqueous extract	40	13.08 cf	1.78^{bd}	32.22 cf	18.10 ^{nsf}
Methanolic extract	10	5.03 c	2.05 cns	44.50 cf	21.70 bd
Methanolic extract	20	14.39 cf	2.02 cns	42.74 cf	21.16 ^{bd}
Methanolic extract	40	$18.87 \mathrm{^{af}}$	1.69 ^{bd}	36.85 cf	21.80 ^{bd}

a, b and c represent significance at P<0.05, P<0.01 and P<0.001 levels, respectively, when compared to normal saline control (10 ml/ kg, IP) d, e and f represent significance at P<0.05, P<0.01 and P<0.001 levels, respectively when compared to MDMA treated group, ns represents non significance when compared to normal saline and MDMA treated control groups

beginning of the experiment. The experiments were performed during the day time (08:00-16:00 hr). Each animal was used only once. A research proposal was prepared according to the guidelines of the Committee for the Purpose of Control and Supervision of Experiments on Animals (CPCSEA). The Institutional Animal Ethics Committee (IAEC) of Mazandaran University of Medical Sciences, Mazandaran, Iran also approved the proposal.

Extract preparation

F. sellowiana leaves were collected from Fajr Citrus Experimental Institute in autumn, 2011. Leaves were dried at room temperature and coarsely grounded. Powder was extracted at room temperature by percolation with methanol (400 ml, 3 times) or water (400 ml, 3 times), separately. The resulting extracts were concentrated using a rotary vacuum until a crude solid extract was obtained. Extracts were dispersed in normal saline as vehicle for pharmacological studies.

Experimental design

Animals were divided in eight groups each one consisted of five male mice. Normal saline (10 ml/kg, IP) was administered to group I, which served as negative control or control group (8).While group II was injected with MDMA (20 mg/ kg, IP) which served as MDMA group. The remaining six groups (10. Aqueous; 20. Aqueous; 40. Aqueous) and (10. Methanolic; 20. Methanolic; 40. Methanolic) were injected with 10, 20 and 40 mg/kg IP of either aqueous or methanolic extract of leaves, respectively. After one hour, animals received an acute dose of MDMA (20 mg/kg, IP) dispersed in normal saline.

Biochemical analyses

Animals were fasted overnight but distilled water was available *ad libitum*. Twenty-four hours postinduction, mice were sacrificed using inhaled diethyl ether anaesthesia. Blood samples, obtained directly from the heart chamber of the anaesthetized mice, were left for complete clotting for about 5 hr before they were centrifuged with Uniscope Laboratory Centrifuge (Model SM 112, Surgifriend Medicals, England) at 3000 rpm for 20 min in order to separate the serum. The serum was carefully separated into new, well labeled, corresponding plain sample bottles at room temperature Serum urea and creatinine were estimated by Berthelot method (Urease enzymatic method) and Jaffe's reaction, respectively, on standard diagnostic test kits of Zist Chimie (Tehran, Iran). Reduced glutathione was estimated according to the method described by Ellman et al (9). The yellow color developed was measured at 412 nm (UV- Visible EZ201, Perkin Elmer: USA).

Histopathological studies

Mice were sacrificed and their kidneys were removed for histopathological examination. The kidneys were completely excised and any extraneous tissue was omitted. Multiple samples were then taken from each kidney (mean size: 3 mm) and placed in 10% neutral buffered formalin. It was then processed into 4-5 μ m thick sections stained with hematoxylin-eosin and observed under a photomicroscope (Model N - 400ME, CEL-TECH Diagnostics, Hamburg, Germany).

Statistical analysis

Statistical analysis was performed using SPSS for Windows (Ver.10, SPSS, Inc., Chicago, USA). Data were analyzed by one-way analysis of variance (ANOVA) followed by Tukey multiple comparison post test and expressed as mean \pm SD. *P*< 0.05 was considered to be significant.

Result

Serum urea

All data are presented in Table 1. As compared to control group, a significant increase in serum urea level was observed in MDMA treated group (P <0.001, Table 1). 10. aqueous and 20. aqueous groups showed a significant dose depended decrease in blood urea levels as compared to MDMA treated group (P<0.001). Aqueous extract showed higher activity than methanolic extract in lowering serum

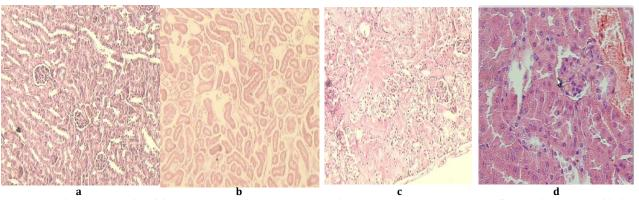

Figure 1. Photomicrograph of lobules from control, MDMA groups and 20. aqueous extract of extract *sellowiana* leaves treated kidney. Left is a representative section of a normal kidney (a), Second, an acute 20 mg/kg, IP of MDMA treated mice kidney (b) Third is a single dose of 20 mg/kg of aqueous extract of leaves, one hour before MDMA injection (c) and the fourth is a single dose of 20 mg/kg of methanolic extract of leaves, one hour before MDMA injection (d) Hematixylin and eosin (X25)

urea concentration but this effect was not statistically significant (P > 0.05).

Serum creatinine

All data are presented in Table 1. MDMA treated group showed a significant increase in serum creatinine level when compared to control group (P < 0.001, Table 1). It was shown that, 40. aqueous and 40. methanolic groups resulted in a significant reversal in the raised serum creatinine levels when compared to MDMA treated group (P < 0.05, Table 1). Other groups did not show any statistically significant activity as compared to MDMA treated group (P > 0.05). The effect was dose dependent but only the highest dose in each groups showed statistically significant activity.

Urea / Creatinine ratio

Serum urea / serum creatinine ratio which is a more useful indicator, was also calculated and presented in Table 1. As compared to control group, a significant increase in this ratio was observed in MDMA treated group (P<0.001). It was recorded that, 10. Aqueous group, and 20. Aqueous groups showed a significant decrease in urea / creatinine ratio as compared to MDMA treated group, respectively. Also, 40. Aqueous extract group was completely effective as It reversed this ratio to normal value (18.10 *vs.* 17.13, P>0.05). Methanolic extracts showed a weak activity in lowering this ratio (P<0.05, as compared to MDMA group).

Kidney glutathione

As shown in Table 1, MDMA treated group showed a significant decrease in glutathione level when compared to control group (P<0.001). Extracts showed a significant and dose depended increase in kidney glutathione as compared to MDMA treated group. Methanolic extract groups showed higher activity in increasing kidney glutathione. Moreover, 40. Methanolic extract as the most potent extract, increased glutathione level from 6.46 (MDMA treated group) to 18.87 μ mol/g (*P*< 0.001, as compared to MDMA group). Normal value was 22.08 μ mol/g (*P*< 0.05, as compared to control group).

Light microscope observation

Light microscope histopathological studies showed significantly decrease in the kidney cellular damage, including necrosis; hemorrhage and edema by aqueous extract treated groups (Figure 1.c) as compared to MDMA treated and control groups (Figures 1a and 1b).

Discussion

MDMA is believed to be the primary toxic constituent that is present in ecstasy. Other toxic constituents have been also identified including MDA (3, 4 methylenedioxy amphetamine) and DOM (4methyl-2,5-dimethoxy amphetamine). MDMA was also shown to be an inhibitor of glutathione peroxidase, which catalyzed the destruction of H_2O_2 of lipid hydroperoxidase by reduced glutathione. Therefore, with inhibition of glutathione peroxidase, there is a reduction in GSH which results in an accelerated lipid peroxidation (10, 11). Antioxidants such as vitamin E and selenium have been proposed to prevent membrane damage of lipid peroxidation not only through glutathione peroxidase but also by allowing hydrogen to be abstracted from their own structure rather than from the allylic hydrogen of on unsaturated lipid, thus interrupting with the free radical chain reaction (12). Treatment with aqueous extract of F. sellowiana leaves showed a significant decrease in the toxicity of MDMA in treated mice (Figure 1c). Accumulation of Feijoa extract components in the kidney as the target organ for toxicity, may be a reason for this protection (13). Our study improved renal protective activity (Table 1). This could be a result of F. sellowiana extract receptor binding, which is sufficient to affect different cells (14). This may be through the mechanism mentioned above as well as good reductive capability of extract to reduce Fe⁺³ to Fe⁺²

by donating electrons, Fe^{+2} chelating activity and / or anti-lipid peroxidation activities (15). Further investigation on individual compounds, in parallel with their *in vivo* antioxidant activities and assessment of different antioxidant mechanisms seem necessary.

Conclusion

Aqueous extract of *F. sellowiana* leaves showed a significant decrease in MDMA-induced nephrotoxicity in mice. The antioxidant activity of *F. sellowiana* may be a possible mechanism.

Acknowledgment

This research was supported by a grant from Mazandaran University of Medical Sciences, Iran. This paper was a Pharm D thesis.

References

1. Shaw GJ, Allen JM, Yates MK. Volatile flavor constituents of *Feijoa (Feijoa sellowiana*) analysis of fruit flesh. J Sci Food Agric 1990; 50:357-361.

2. Vutto ML, Basile A, Moscatiello V, Desole P, Castaldo-Cobianchi R, Laghie E, *et al.* Antimicrobial and antioxidant activities of *Feijoa sellowiana* fruit. Int J Antimicrob Agents 2000; 13:197-201.

3. Motohashi N, Kawase M, Shirataki Y, Tani S, Saito S, Sakagami H, *et al.* Biological activity of *Feijoa* peel extracts. Anticancer Res 2000; 20:4323-4329.

4. Ebrahimzadeh MA, Hosseinimehr SJ, Hamidinia A, Jafari M. Antioxidant and free radical scavenging activity of *Feijoa sallowiana* fruits peel and leaves. Pharmacologyonline 2008; 1: 7-14.

5. Ielpo MT, Basile A, Miranda R, Moscatiello V, Nappo C, Sorbo, *et al.* Immunopharmacological properties of flavonoids. Fitoterapia 2000; 71:S101-109.

6. Carvalho M, Hawksworth G, Milhazes N, Borges F, Monks TJ, Fernandes E, *et al.* Role of metabolites in MDMA (ecstasy) - induced nephrotoxicity: an *in vitro* study using rat and human renal proximal tubular cells. Arch Toxicol 2002; 76:58158-58158.

7. Karami M, Salehi H, Naghshvar F. Study of histopathology and antioxidant activity of methanolic extract of *Feijoa Sellowiana* against dosage induced by MDMA in mouse liver. Pharmacologyonline 2008; 3:315-321.

8. Karami M and Gohari AR. Effects of Root Extracts of Withania Coagulans on Withdrawal Syndrome in Albino Mice. Pharmaceutical Crops 2012; 3: 125-128. 9. Ellman GL. Tissue sulfhydryl groups. Arch Biochem Biophys 1959; 82:70-71.

10. Kalant H. The pharmacology and toxicology of ecstasy (MDMA) and related drugs. Can Med Assoc J 2001; 165:917-928.

11. Torres AM, Ochoa JE, Elias MM. Role of lipid peroxidation on renal dysfunction associated with glutathione depletion. Toxicology 1991; 70:163-172.

12. Bus FS, Gibson RF. Lipid peroxidation and its role in toxicology. In: Hadjson ED. Reviews in Biochemical Toxicology. North Holland: Elsevier; 1979.p.1249-1254.

13. Ebrahimzadeh MA, Hosseinimehr SJ, Hamidinia A, Jafari M. Antioxidant and free radical scavenging activity of *Feijoa sallowiana* fruits peel and leaves. Pharmacologyonline 2008; 1:7-14.

14.Vuotto ML, Basile A, Moscatiello V, De Sole P, Castaldo-Cobianchi R, Laghi E, *et al.* Antimicrobial and antioxidant activities of *Feijoa sellowiana* fruit. Int J Antimicrob Agents 2000; 13:197-201.

15. Donfack JH, Njayou FN, Rodrigue TK, Chuisseu DD, Tchana NA, Vita FP, *et al.* Study of a hepatoprotective and antioxidant fraction from *Erythrina Senegalensis* stem bark extract: *In-vitro* and *in vivo*. Pharmacologyonline 2008; 1:120-130.