Iranian Journal of Basic Medical Sciences

ijbms.mums.ac.ir

J=MS

Evaluation of cutaneous wound healing activity of *Malva sylvestris* aqueous extract in BALB/c mice

Mohammad Afshar ^{1, 2}, Behdad Ravarian ^{3*}, Mahmoud Zardast ⁴, Seyed Adel Moallem ^{2, 5, 6}, Mohammad Hasanpour Fard ⁷, Masoomeh Valavi ⁸

¹ Department of Anatomy, Faculty of Medicine, Birjand University of Medical Sciences, Birjand, Iran

² Medical Toxicology Research Centre, Mashhad University of Medical Sciences, Mashhad, Iran

³ Department of Medical Science, Faculty of Medicine, Birjand University of Medical Sciences, Birjand, Iran

⁴ Department of Pathology, Birjand University of Medical Sciences, Birjand, Iran

⁵ Department of Pharmacodynamics and Toxicology, School of Pharmacy, Mashhad University of Medical Sciences, Mashhad, Iran

⁶ Pharmaceutical Sciences Research Centre, Mashhad University of Medical Sciences, Mashhad, Iran

⁷ Department of Pharmacology, Birjand University of Medical Sciences, Birjand, Iran

⁸ Department of Animal Sciences, Birjand University, Birjand, Iran

ARTICLE INFO	ABSTRACT		
<i>Article type:</i> Short communication	Objective (s): The aim of this study was to evaluate the effects of <i>Malva sylvestris</i> aqueous extract on cutaneous wound healing in BALB/c mice.		
<i>Article history:</i> Received: Oct 12, 2014 Accepted: Feb 17, 2015	<i>Materials and Methods:</i> Twenty seven male BALB/c mice (2.5 months of age) were used. A cut wound (superficial fascia depth) was made locally. The mice were then divided into three groups: the first, second and third groups received topical administration of <i>M. sylvestris</i> 1% aqueous extract, silver sulfadiazine topical cream and cold cream (positive and negative control groups),		
<i>Keywords:</i> Malva sylvestris Mice Skin Wound healing	respectively. On days 4, 7 and 10 excisional biopsies were performed and wound healing was evaluated histopathologically. The data were analyzed by the ANOVA and Tukey statistical tests. <i>Results:</i> On days 4 and 7, the numbers of inflammatory cells in the silver sulfadiazine and <i>M. sylvestris</i> -treated groups were significantly lower than the control group and keratinization at the edges of the wound in both groups was significantly higher than the control group. On the tenth day of the study, the <i>Malva</i> -treated mice showed better healing features and less fibrosis and scar formation, and also fewer hair follicles were damaged in this group. On the tenth day of the study the numbers of inflammatory cells in <i>M. sylvestris</i> and silver sulfadiazine-treated groups were significantly lower than the control group. <i>Conclusion:</i> The present study supports the beneficial effects of <i>M. sylvestris</i> on the wound healing process and suggests a potential clinical application.		

Please cite this paper as:

Afshar M, Ravarian B, Zardast M, Moallem SA, Hasanpour Fard M, Valavi M. Evaluation of cutaneous wound healing activity of *Malva sylvestris* aqueous extract in BALB/c mice. Iran J Basic Med Sci 2015; 18:616-622.

Introduction

The skin is the largest organ of the human body and plays a major role in maintaining homeostasis and protection (1). Maintaining skin integrity is critical for protection against loss of water, bleeding, infection with invasive microorganisms, and to regulate body temperature; as well as an undeniable role in beauty and psychological effects on people (2). Cutaneous wound healing occurs in a really complex process (2, 3). Wound healing takes place in three overlapping phases: inflammatory, proliferative and remodeling. In the inflammatory phase several types of inflammatory cells attend to the injury site and in addition to their phagocytic and anti-microbial activity, they play an important role in helping the wound healing process (2-5). The proliferative phase involves the creation of a permeability barrier (re-epithelization) as well as the establishment of an appropriate blood supply (neovascularization) and reinforcement of the injured tissue (fibroplasia) (2, 3). Remodeling, the third phase of wound healing, consists of deposition of matrix materials and their subsequent change over time (2, 3). Several studies have shown that natural and herbal medicines can affect wound healing (6-13).

Various kinds of topical ointments and creams have been used to treat wounds. However, with the interest in complementary medicine during the recent years, application of various oils and natural products has been proposed for treating burn wounds (14, 15). *M. sylvestris*, locally known as "Panirak" is an herbaceous, perennial plant. The most commonly used parts of the plant are flowers and leaves without

^{*}Corresponding author: Behdad Ravarian. Department of Medical Science, Faculty of Medicine, Birjand University of Medical Sciences, Birjand, Iran. Tel: +98-935-9451508; +98-915-5109388; email: ravibood@gmail.com

petiole. The active ingredients include mucilage, tannins, malvyn and malvydyn (14, 16, 17). The plant leaves are also the richest in nutraceuticals such as powerful antioxidants (phenols, flavonoids, carotenoids, and tocopherols), unsaturated fatty acids (e.g. α-linolenic acid) and minerals measured in ash content (18). In various herbal references, several medical uses for M. sylvestris such as laxative, diuretic and anti-cough, are listed (14, 16). Anti-inflammatory, antimicrobial and antioxidant activities of this plant have been shown by many studies (19-21). The mixture of *M. sylvestris* with cetylpyridinium chloride demonstrated antimicrobial activity against 28 strains of Staphylococcus aureus (22). Edema induced by carrageenan and formalin was reduced to 60% in mice taking an aqueous extract of M. sylvestris (23). Moreover, methanolic extracts obtained from the leaves have very strong antioxidant properties and lipid peroxidation in liposomes and brain cell homogenates (18). These reports suggest that M. sylvestris is a good candidate for wound healing. However, there are few and somehow controversial studies concerning the effect of this drug on wound healing. In one study in 2010, Pirbalouti et al showed rat wounds treated with M. sylvestris extract had significant smaller sizes than other groups. Also, collagen fibers in the skin of rats in this treatment group were more organized than the other groups (21). On the other hand, Kovalik et al could not find any beneficial effect for M. sylvestris in the treatment of oral wounds in their study (24).

In the current study, we evaluated the effects of *M. sylvestris* aqueous extract on cutaneous wound healing in mice.

Materials and Methods

All procedures were approved by the Medical Ethics Committee of Mashhad University of Medical Sciences.

Plant material and extract preparation

To prepare the aqueous extract of *M. sylvestris*, the plants were collected from the suburb of Birjand city, Iran in the Summer of 2014 and then dried in the shade. A sample of this plant was confirmed by the resident botanist and a documented sample was kept in the Herbarium of Birjand University of Medical Sciences (code 324). The dried plant flowers were milled, powdered and then their aqueous extract was obtained, and dried samples were prepared with a freeze-dryer machine. Topical 1% cream was prepared and the dried aqueous extract was mixed with cold cream.

Experiment animals

In this study, 27 mature (2.5 months of age) male BALB/C mice were used. Mice were purchased from Pasteur Institute, Iran, and were housed in clean, individual cages and had free access to water and standard pellet diet. They were kept in standard environment of 12 hr light/dark cycle, 22±1°C temperature; the air humidity was 60±5%.

Experiment design and wound healing evaluation

First, mice were anesthetized with intraperitoneal injection of ketamine 70 mg/kg. Then, their dorsal skin was shaved. A cut wound with a length of 5 mm was induced locally measuring the depth of the superficial fascia using a surgical blade and toothed forceps (in order to have uniform depth in all wounds). The mice with wounds deeper than superficial fascia and involving the muscles were excluded from the study. The mice were then divided into three groups. To the first group's wounds, M. sylvestris aqueous extract was applied and the second group as the positive control, received silver sulfadiazine topical cream 1%; the third group received cold cream, as the negative control group, All groups received the treatment twice daily at 8:00 am and 8:00 pm; equal number of mice from each group were selected on days 4, 7 and 10 (10). Excisional biopsies were taken from the back skin and were fixed in 10% formaldehyde solution and then samples were prepared for tissue processing. After preparing the tissue slides, 10 slides from each sample were randomly selected, and were stained with Hematoxylin and Eosin and also with the Trichrome Masson staining protocol. Photos were taken from all slides using a camera-equipped microscope. Finally, two pathologists that were not aware of the slide classifications evaluated the slides and reported the results.

Data analysis

The mean of the values and standard deviations were used to describe the quantitative data, and frequency index was used for qualitative data. One-way ANOVA test was used to compare the variables in groups with each other, and in case of significant results, Tukey test was used. Data analysis was done using SPSS statistical software (ver.16), and data were considered significant at *P*-values \leq 0.05.

Results

Sample survey on day 4

The numbers of inflammatory cells, poly morphonuclear (PMN) and mononuclear (MN) cells in the silver sulfadiazine and *M. sylvestris* treated groups were significantly lower than the control group (*P*-value<0.0001). However, the types of inflammatory cells did not show significant differences in the three groups (Table 1). Edema was slightly higher in the negative control group than in the other groups. The study of connective tissue evolution showed some granulation tissue formation in the M. sylvestris treated group. Also, this group did not have any fibrous tissue on the 4th day. The amount of granulation tissue in the silver sulfadiazine-treated group was similar to the M. sylvestris group. However, the negative control group did not show signs of granulation tissue formation on this day. Keratinization at the edges of the wound in the *M. sylvestris* treated group was significantly higher than the control group (P-value=0.01) (Table 1).

<i>P</i> -value [¥]	Control group (cold cream)	Silver sulfadiazine topical cream	Malva sylvestris aqueous extract		
<0.0001	80±10.5	44.8±8.5	40.4± 7*	Number of inflammatory cell (Cell/HPF)	tivity
-	93%	87%	85%	Type of inflammatory cell (PMN %)	Inflammatory activity
-	7%	13%	15%	Type of inflammatory cell (MN %)	amme
-	++/+++	++	++	Edema	Infl
-	+	+	+	Fibroblast density	
-	100%	100%	100%	Fibroblast activity (%)	epair
-	100%	100%	100%	Fibroblast morphology (% of flump or active cells)	Connective tissue repair
-	-	-	-	Collagen synthesis	ctive ti
-	0	0	0	Collagen fibers thickness (micrometer)	Connee
-	-/+	+/-	+/-	Granulation tissue formation	
-	damaged	damaged	damaged	Basal layer	ir
-	undetectable	undetectable	undetectable	Scar formation	Epithelial tissue repair
-	0	0	0	Number of wound surface epidermal layers	ıl tissu
0.01	1±0.2 layer	1±0.3 layer	2±0.5 layer	Wound edge keratinization	ithelia
-	Some necrotic follicles	Some necrotic follicles	Some necrotic follicles	Hair follicles in the scar tissue	Ep
0.68	19±3.1	18±4.5	20±2.7*	Hair follicles in the wound edge	

Table 1. Wound healing parameters in three groups on day 4

* Mean ± SD[¥] Anova and Tukey tests; - low, -/+ low to mild, +/- very mild, + mild, ++ mild to moderate, +++ moderate, ++++ severe

Sample survey on day 7

On the seventh day of the study, in all groups epithelial lining met both sides of the wound (Figure 1: D, E and F). The numbers of inflammatory cells (PMN and MN) in the *M. sylvestris* and silver sulfadiazine-treated groups were significantly lower than the control group (*P*-value<0.0001), although there was no significant difference between these two groups (*P*-value=0.13). Edema was mild in the *M. sylvestris* group compared to a moderate edema in the other groups (Table 2).

Our evaluation showed that the collagen fibers had begun to form in the *M. sylvestris* and silver sulfadiazine treated groups in this day, but there was no sign of collagen formation in the control group. The thickness of collagen fibers was not significantly different between the *M. sylvestris* and Silver sulfadiazine treated groups (*P*-value=0.063). The wound surface of epidermal layers in the *M. sylvestris* and silver sulfadiazine treated groups was significantly higher than the control group (*P*-value=0.007), with no significant difference between these two groups (Table 2).

Sample survey on day 10

The sample survey on the tenth day of the study showed better healing features and less fibrosis and scar formation in the *M. sylvestris*-treated mice, also less hair follicles were damaged in this group, and PMN cells were rarely seen (Figure 1: G). The silver sulfadiazinetreated group showed moderate scar formation and a slight damage to hair follicles was detectable (Table 3). PMN cells were rarely seen (Figure 1: H).

Finally in the control group which only received cold cream, wound healing process was delayed in comparison with the other two groups. Larger scar formation was seen in this group and mononuclear inflammatory cells were still present in the tissue samples (Tables 3). The numbers of inflammatory cells and the percentage of PMN cells in the *M. sylvestris* and silver sulfadiazine treated groups on the tenth day of the study were significantly lower than the control group (*P*-value<0.0001 in both), with no significant difference between these two groups (*P*-value=0.48). On this day, the majority of fibroblast cells in the *M. sylvestris*-treated mice were fusiform (inactive), and collagen synthesis in this group was more than the

Table 2. Wound healing parameters in three groups on day 7

P-value ¥	Control group (cold cream)	Silver sulfadiazine topical cream	Malva sylvestris aqueous extract		
< 0.0001	70.1±9.9	41± 10.5	32 ± 8*	Number of inflammatory cell (Cell/HPF)	Ŋ
-	40%	22%	20%	Type of inflammatory cell (PMN %)	Inflammatory activity
-	60%	78%	80%	Type of inflammatory cell (MN %)	act
-	++	++	+	Edema	II
-	++	++/+++	+++	Fibroblast density	
0.67	97%	92%	90%	Fibroblast activity (%)	epair
-	97%	92%	90%	Fibroblast morphology (% of flump or active cells)	Connective tissue repair
-	-	+	+	Collagen synthesis	ctive t
< 0.0001	0	8.2 ± 1.6	10.1±2.6	Collagen fibers thickness (micrometer)	onne
-	++	++/+++	+++	Granulation tissue formation	0
-	Completely formed (with mild edema of the basal layer)	Completely formed (with mild edema of the basal layer)	Completely formed (with mild edema of the basal layer)	Basal layer	Epithelial tissue repair
-	undetectable	undetectable	undetectable	Scar formation	ssue
0.007	3±1.6	4± 2	6± 2.2*	Number of wound surface epidermal layers	lial ti
0.008	1.9±0.8 layer	2.1±1 layer	3.9±1.1* layer	Wound edge keratinization	pithe
-	Not seen	Not seen	Not seen	Hair follicles in the scar tissue	Ш
0.54	18.9± 7.3	20.9±4	21.7±5.6*	Hair follicles in the wound edge	

* Mean ± SD¥ ANOVA and Tukey tests; - low, -/+ low to mild, +/- very mild, + mild, ++ mild to moderate, +++ moderate, ++++ severe

Table 3. Wound healing parameters in three groups on day 10

<i>P</i> -value [¥]	Control group (cold cream)	Silver sulfadiazine topical cream	Malva sylvestris aqueous extract		
< 0.0001	40.1± 9.4	8.1± 4.2	4.9±2.3*	Number of inflammatory cell (Cell/HPF)	
-	13.7%	1.9%	1.1%	Type of inflammatory cell (PMN %)	Inflammatory activity
-	86.3%	98.1%	98.9%	Type of inflammatory cell (MN %)	Inflamı acti
-	+	+/-	-/+	Edema	
-	++/+++	++++/+++	+++++	Fibroblast density	ц
< 0.0001	90%	30%	5%	Fibroblast activity (%)	repai
	90%	30.%	5%*	Fibroblast morphology (% of flump or active cells)	Connective tissue repair
-	+	+++/++	+++	Collagen synthesis	ective
< 0.0001	9.1±3.7	19.8±7	19.9±6.1*	Collagen fibers thickness (micrometer)	Conn
-	++	+/-	-/+	Granulation tissue formation	
-	Completely formed (with mild edema of the basal layer)	Completely formed (without edema of the basal layer)	Completely formed (without edema of the basal layer)	Basal layer	sue
-	Scar tissue has not yet formed	Moderate scar formation	Mild scar formation	Scar formation	Epithelial tissue repair
0.65	4±2.3	4.1±2.4	5±2.3*	Number of wound surface epidermal layers	theli rej
0.018	3.1±2.6 layer	4.1±2.4 layer	6.1±2.6* layer	Wound edge keratinization	Epi
-	Not seen	Not seen	Not seen	Hair follicles in the scar tissue	
0.025	18.2±5.6	23.7±7.5	27.3±7.7*	Hair follicles in the wound edge	

* Mean ± SD[¥] ANOVA and Tukey tests; - low, -/+ low to mild, +/- very mild, + mild, ++ mild to moderate, +++ moderate, ++++ severe

other two groups. The thickness of the collagen fibers in the *M. sylvestris* and silver sulfadiazine-treated groups was almost similar (*P*-value=0.9). However, both had a higher thickness than the control group (Figure 2), (*P*-value<0.0001). On the last day of the study, the number of epidermal layers on the wound surface did not differ significantly in the studied groups (*P*-value=0.65). However, wound edge keratinization in the *M. sylvestris* and silver sulfadiazine-treated groups was significantly higher than the control group (*P*-value=0.018).

Discussion

From the beginning of the study (on day 4) there was less inflammation in the M. sylvestris-treated mice than other groups. Although later in the study (on days 7 and 10) this group had statistically the same amount of inflammation as the silver sulfadiazine-treated group. Several studies have shown the antiinflammatory effects of *M. sylvestris* extract (20, 22, 23, 25, 26). In the studies of Pirbalouti et al, the amount of inflammatory cell infiltration in the M. sylvestris-treated group was lower than the other groups which is similar to our results (15, 20, 21). There is also another study supporting the anti-inflammatory effects of *M. sylvestris* extract which indicates a strong anti-inflammatory activity of this plant (23). In this study, the effect of *M. sylvestris* was tested in mice taking a 100 mg/kg oral dose of the aqueous extract. Edema induced by carrageenan and formalin was decreased to 60% in both the chronic and acute inflammation models. Chiclanda *et al* showed that Malva cream significantly inhibited the edema that was induced by carrageenan. This effect was higher than what was acquired with a cream containing 2% indomethacin (as a positive a potent nonselective inhibitor control), of cyclooxygenase-2(27). These data have confirmed the topical anti-inflammatory effects of this plant.

Using the *M. sylvestris* aqueous extract in our study caused improvement of the wound healing process, connective tissue formation and re-epithelization. On days 4 and 7, the amount of granulation tissue in the group treated with this plant was more than the other two groups. In fact, the granulation tissue formation had started earlier in the M. sylvestris treated group, thus, there was less of this tissue available on the tenth day and more than 95% of it changed to fibrous tissue. Also, collagen synthesis in this group was more than the control group but did not differ significantly with the silver sulfadiazine-treated group. However, the studies done on the effects of this plant on the wound healing process have had conflicting results, but most of them support the effectiveness of this plant (15, 18, 20, 23). In Pirbalouti et al study, histopathological survey on days 9 and 18 of wound healing, showed more organized collagen fibers and fibroblasts and less inflammation in the *M. sylvestris* treated group (20).

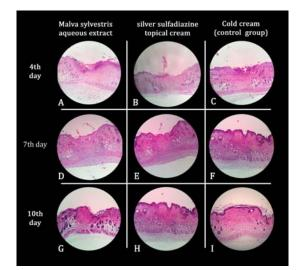

Figure 1. Microscopic pictures of wound healing processes in *Malva sylvestris* (A, D and G), silver sulfodiazinone (B,E and H) and cold cream (C, F and I) on days 4, 7 and 10 of this study based on hematoxylin and eosin (H& E) stained slides (40x)

Some of the studies supported the idea of further wound size reduction in the early days when using the M. sylvestris extract (20, 21). However, some other studies such as the Kovalik *et al* study do not support the wound healing activity of this plant (24). Some of the beneficial effects of this plant on wound healing could be caused by its antimicrobial and antioxidant activities. In Zare et al study, all forms of M. sylvestris antimicrobial extracts had activity against Staphylococcus aureus. aureus and Pseudomonas aeruginosa (28). Watanabe et al showed that mouth washes based on cetylpyridinium chloride (CPC) mixed with М. sylvestris extract displayed stronger antimicrobial activities than those containing only CPC. This mixture showed antimicrobial activity against 28 strains of S. aureus, while mouth washes containing only CPC showed antimicrobial activity against only three strains (22). The antioxidant capacity of M. sylvestris has also been confirmed in different investigations. Methanolic extracts of flowers and leaves were evaluated by several different assays and models, including diphenyl-2-picrylhydrazyl radical absorption neutralization of linoleate free radicals and beta-carotene models. All parts of this plant were shown to have antioxidant activity (13, 29). As mentioned before, therapeutic parts of *M. sylvestris* (leaves and flowers) contain known powerful antioxidants. antimicrobial and strong antiinflammatory effects. These effects may be responsible for the plant's beneficial effects on the wound healing process (15, 20, 22, 23, 26).

Conclusion

The results of the present study support the beneficial effects of this plant on wound healing process and its potential clinical applications.

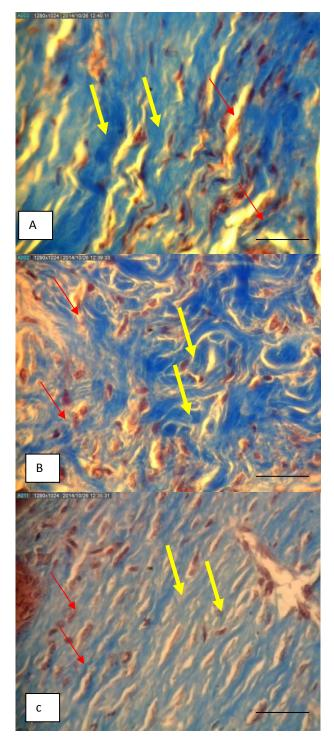

Figure 2. Microscopic pictures of derm skin of mice that showed thickness of collagen fiber and color density in the *Malva sylvestris* group (A), silver sulfadiazine group (B) and cold cream group (C) on day 10 (Trichrome masson staining, X400); yellow arrow: collagen fibers, red arrow: fibroblast cells; bar = $50 \,\mu\text{m}$

The authors of this study recommend the evaluation of all effective ingredients of this plant on wound healing process and using the most effective compounds in wound healing topical treatments.

Acknowledgment

This study is part of a medical student thesis and has been funded by a joint research grant (code: 920483) between Mashhad University of Medical Sciences, Mashhad, Iran and Birjand University of Medical Sciences, Birjand, Iran. The authors are thankful to Mr seyyed Amirreza Mohajeri and MR Seyyed Amin Nabavi for their technical support.

References

1. Kahan V, Andersen M, Tomimori J, Tufik S. Stress, immunity and skin collagen integrity: evidence from animal models and clinical conditions. Brain Behav Immun 2009;23:1089-1095.

2. Bolognia JL, Jorizzo JL, Rapini R. Dermatology. eed. Mosby Elsevier; 2008.

3. Pakyari M, Farrokhi A, Maharlooei MK, Ghahary A. Critical role of transforming growth factor beta in different phases of wound healing. Adv Wound Care 2013;2:215-224.

4. Martin P. Wound healing--aiming for perfect skin regeneration. Science 1997;276:75-81.

5. Baum CL, Arpey CJ. Normal Cutaneous Wound Healing: Clinical Correlation with Cellular and Molecular Events. Dermatol Surg 2005;31:674-686.

6. Adikwu M, Attama A, Akah P. Natural products in wound healing. Ethnopharmacology 2008:87-100.

7. Fatima Ad, Modolo LV, Conegero Sanches AC, Porto RR. Wound healing agents: the role of natural and non-natural products in drug development. Mini Rev Med Chem 2008;8:879-888.

8. Kumar B, Vijayakumar M, Govindarajan R, Pushpangadan P. Ethnopharmacological approaches to wound healing-exploring medicinal plants of India. J Ethnopharmacol 2007;114:103-113.

9. Davis SC, Perez R. Cosmeceuticals and natural products: wound healing. Clin Dermatol 2009;27:502-506.

10. Ghaderi R, Afshar M, Akhbarie H, Golalipour MJ. Comparison of the efficacy of honey and animal oil in accelerating healing of full thickness wound of mice skin. Int J Morphol 2010;28:193-198.

11. Conforti F, Sosa S, Marrelli M, Menichini F, Statti GA, Uzunov D, *et al. In vivo* anti-inflammatory and *in vitro* antioxidant activities of Mediterranean dietary plants. J Ethnopharmacol 2008;116:144-151.

12. Villegas LF, Fernandez ID, Maldonado H, Torres R, Zavaleta A, Vaisberg AJ, *et al.* Evaluation of the wound-healing activity of selected traditional medicinal plants from Peru. J Ethnopharmacol 1997;55:193-200.

13. Miraldi E, Ferri S, Mostaghimi V. Botanical drugs and preparations in the traditional medicine of West Azerbaijan (Iran). J Ethnopharmacol 2001;75:77-87.

14. Emami AM. Handbook of pharmaceutical Herbs. 2nd ed. Tehran : Iran University of Medical Sciences; 2010.

15. Pirbalouti AG, Yousefi M, Nazari H, Karimi I, Koohpayeh A. Evaluation of burn healing properties of Arnebia euchroma and Malva sylvestris. Electron J Biol 2009;5:62-66. 16. Emami A. Botanical Medicine. 2nd ed. Mashhad: Mashhad University of Medical Sciences; 2011.

17. Tomoda M, Gonda R, Shimizu N, Yamada H. Plant mucilages. XLII. An anti-complementary mucilage from the leaves of Malva sylvestris var. mauritiana. Chem Pharm Bull 1989;37:3029-3032.

18. Barros L, Carvalho AM, Ferreira IC. Leaves, flowers, immature fruits and leafy flowered stems of Malva sylvestris: a comparative study of the nutraceutical potential and composition. Food Chem Toxicol 2010;48:1466-1472.

19. Billeter M, Meier B, Sticher O. 8-hydroxyflavonoid glucuronides from Malva sylvestris. Phytochem 1991;30:987-990.

20. Pirbalouti AG, Azizi S, Koohpayeh A, Hamedi B. Wound healing activity of Malva sylvestris and Punica granatum in alloxan-induced diabetic rats. Acta Pol Pharm 2010;67:511-516.

21. Pirbalouti AG, Koohpyeh A. Wound healing activity of extracts of Malva sylvestris and Stachys lavandulifolia. Int J Biol 2010;3:174.

22. Watanabe E, Tanomaru JM, Nascimento AP, Matoba-Junior F, Tanomaru-Filho M, Yoko Ito I. Determination of the maximum inhibitory dilution of cetylpyridinium chloride-based mouthwashes against Staphylococcus aureus: an *in vitro* study. J Appl Oral Sci 2008;16:275-279.

23. Sleiman N, Daher C. Malva sylvestris water extract: a potential anti-inflammatory and anti-ulcerogenic remedy. Planta Med 2009;75:PH10.

24. Kovalik AC, Bisetto P, Pochapski MT, Campagnoli EB, Pilatti GL, Santos FA. Effects of an orabase formulation with ethanolic extract of Malva sylvestris L. in oral wound healing in rats. J Med Food 2014;17:618-624.

25. Cheng C, Wang Z. Bacteriostasic activity of anthocyanin of Malva sylvestris. J For Res 2006;17:83-85.

26. Yousefi M. Malva Sylvestris in the treatment of hand eczema. Iran J Dermatol 2010;13:131-134.

27. Chiclana CF, Enrique A, Consolini A. antiinflammatory activity of Malva sylvestris L. (Malvaceae) on carragenin-induced edema in rats. Lat Am J Pharm 2009; 28:275-278.

28. Zare P, Mahmoudi R, Shadfar S, Ehsani A, Afrazeh Y, Saeedan A, *et al.* Efficacy of chloroform, ethanol and water extracts of medicinal plants, Malva sylvestris and Malva neglecta on some bacterial and fungal contaminants of wound infections. J Med Plants Res 2012;6:4550-4552.

29. Ugurlu E, Secmen O. Medicinal plants popularly used in the villages of Yunt Mountain (Manisa-Turkey). Fitoterapia 2008;79:126-131.