Iranian Journal of Basic Medical Sciences

IJ=MS

ijbms.mums.ac.ir

Inhibition of aluminum chloride-induced amyloid Aß peptide accumulation and brain neurodegeneration by *Bougainvillea* spectabilis flower decoction

Omar ME Abdel-Salam 1*, Marwa El-Sayed El-Shamarka 1, Eman R Youness 2, Nermeen Shaffie 3

- ¹ Department of Toxicology and Narcotics, National Research Centre, Cairo, Egypt
- ² Department of Medical Biochemistry, National Research Centre, Cairo, Egypt
- ³ Department of Pathology, National Research Centre, Cairo, Egypt

ARTICLE INFO

Article type: Original

Article history: Received: Accepted:

Keywords:

Aluminum chloride Amyloid Aβ Bougainvillea spectabilisflowers Interleukin-6 Neurodegeneration Oxidative stress Paraoxonase

ABSTRACT

Objective(s): To investigate the potential therapeutic effect of *Bougainvillea spectabilis* flower decoction on aluminum chloride (AlCl₂)-induced neurotoxicity.

Materials and Methods: Rats received daily intraperitoneal injections of AlCl₃ at 10 mg/kg for two months and were treated with *B. spectabilis* decoction at 50 or 100 mg/kg or saline during the 2nd month of the study. The control group received saline. Brain malondialdehyde (MDA), nitric oxide (NO), reduced glutathione (GSH), acetylcholinesterase (AChE), amyloid $A\beta$ peptide, and interleukin-6 (IL-6) concentrations and paraoxonase-1 (PON-1) activity were determined and brain histology was done. Behavioral and neurological testing included Morris water maze (WMZ), Y maze, and wire hanging. *Results:* Compared with saline controls, AlCl₃ significantly increased brain MDA and NO along with decreased GSH and PON-1 activity. It also increased AChE, IL-6, and amyloid $A\beta$ concentrations. AlCl₃ impaired motor strength and memory performance and caused brain neurodegeneration. *B. spectabilis* decoction given at 50 or 100 mg/kg protected against the biochemical and histopathological alterations evoked by AlCl₃ by alleviating the increase in MDA and NO, and decrease in GSH and PON-1 activity. *B. spectabilis* decoction showed no significant effect on AChE but markedly decreased IL-6 and amyloid $A\beta$ in the brain of AlCl₃-treated rats. It also restored memory performance and motor strength, and protected against AlCl₃-induced neurodegeneration.

Conclusion: These results suggest that *B. spectabilis* flower decoction might prove of value in the treatment of Alzheimer's disease.

► Please cite this article as:

Abdel-Salam OME, El-Shamarka MES, Youness ER, Shaffie N. Inhibition of aluminum chloride-induced amyloid Aβ peptide accumulation and brain neurodegeneration by *Bougainvillea spectabilis* flower decoction. Iran J Basic Med Sci 2021; 24:1437-1445. doi:https://dx.doi.org/

Introduction

Alzheimer's disease is the most neurodegenerative disorder in old age and the leading cause of dementia in late-life which leads to significant socioeconomic burden and reduced quality of life (1). The disease is primarily sporadic, but it also occurs in rare familial forms (2). The sporadic form accounts for about 95% of cases (3). Loss of recent memory and difficulty in acquisition of new information can be seen in the early stages of Alzheimer's disease. This can be followed several years later by profound memory loss, cognitive decline, and behavioral changes, leading ultimately to death within 7-10 years of diagnosis (4, 5). The neuropathologic hallmarks of the disease are the presence of senile or β-amyloid plaques, neurofibrillary tangles along with neuronal and synaptic loss, and brain atrophy. The senile plaques are extracellular deposits of amyloid-beta (Aβ40 and Aβ42) peptides resulting from the abnormal processing of amyloid precursor protein by β- and γ-secretases. The neurofibrillary tangles are intracellular aggregates of the hyperphosphorylated microtubule-associated protein tau. In Alzheimer's disease, there is also loss of cholinergic neurons of the basal forebrain. It is largely thought that the

accumulation of AB peptides represents an important early event in the cascade of events leading to neuronal death in Alzheimer's disease (6, 7). In this context, evidence suggests that the most toxic species are soluble Aβ oligomers that trigger oxidative stress and inflammation (8). The main neurochemical deficit in Alzheimer's disease is reduced acetylcholine content and choline acetyltransferase activity in the nucleus basalis of Meynert and hippocampus (9). Therefore, cholinesterase inhibitors that increase the availability of acetylcholine and cholinergic activity are clinically used to treat patients with Alzheimer's disease. There is evidence that the centrally acting cholinesterase inhibitors donepezil, rivastigmine, and galantamine are effective in improving cognition in mild to moderate disease (10).

Presently, few drugs are available to ease the life of patients with Alzheimer's disease and there is a small opportunity to find more than a few remedies by the year 2025 (1). It is clear, therefore, that there is a need for increased research efforts to find new therapeutics to treat Alzheimer's disease.

There is increasingly available evidence from human and animal studies that implicates exposure to aluminum (Al) in the pathogenesis of sporadic Alzheimer's disease (11, 12). The metal has widespread use in building and construction, electrical conductors and equipment, aluminum foil, cans, antacids, entericcoated aspirin, and deodorants (13). A significant increase in Al was found in the brain from sporadic and familial forms of Alzheimer's disease compared with controls that had no evidence of neurodegeneration (12). Moreover, Al was detected in amyloid fibers in cores of senile plaques in the hippocampus and temporal lobe of patients with Alzheimer's disease (14). Animal studies have shown that exposure to Al salts caused oxidative stress, neuroinflammation, memory deterioration, and β-amyloid deposits similar to those found in Alzheimer's disease (11, 15). Mice exposed to aluminum sulfate in drinking water developed Aβ deposits in their cerebral cortex (16) while IP injection of AlCl₂ resulted in cortical atrophy, neuronal shrinkage, and amyloid deposition in the rat brain (17). Mice receiving subcutaneous injections of AlOH, showed evidence of increased apoptosis of motor neurons and reactive astrocytes and microglia in the spinal cord and cerebral cortex (18). Studies also showed a significant increase in acetylcholinesterase (AChE) activity in the brain (19) and serum (20) of AlCl₃-treated rodents. AChE is the main enzyme responsible for ACh breakdown, which results in termination of ACh action in the neuronal synapse (21). The Al-based rodent model for Alzheimer's disease, therefore, is useful in the search for possible therapeutic interventions for Alzheimer's disease (22).

Bougainvillea (family: Nyctaginaceae) is a popular ornamental plant used for decorating gardens because of its colorful flower bracts of red, pink, white, and yellow varieties. It is grown in many parts of the world in tropical and subtropical areas (23). The most widely available species are Bougainvillea buttiana, Bougainvillea glabra, Bougainvillea spectabilis, and Bougainvillea peruviana (24). Bougainvillea species have been used in folk medicine. Nevertheless, there are very few studies of extracts of their flowers in experimental animals. These studies showed anti-inflammatory (25), hypoglycaemic, hypolipidemic (26), and neuroprotective activities (27). Methanolic/water extracts of B. spectabilis were shown to protect against brain, liver, and kidney damage caused by rotenone in rats (27). In the present study, we aimed to investigate the effect of flower decoction from B. spectabilis in the model of Alzheimer's disease caused by AlCl₂ administration in rats. The effect of *B. spectabilis* flower decoction was examined at the biochemical, behavioral, and histological levels.

Materials and Methods

Animals

The study was carried out using male Sprague–Dawley rats (160-180 g). Animals were group-housed under temperature and light-controlled conditions and allowed free access to standard laboratory rodent chow and water *ad libitum* during the study. Animal procedures followed the recommendations of the Ethics Committee of the National Research Centre and the National Institutes of Health Guide for Care and Use of Laboratory Animals (publication no. 85-23, revised 1985).

Chemicals and reagents

Aluminum chloride (Sigma-Aldrich, St Louis, MO, USA) was dissolved in distilled water and injected intraperitoneally (IP) daily at a dose of 10 mg/kg. The acetylcholinesterase (AChE) kit was purchased from NOVA (Bioneovan Co., Ltd., DaXing Industry Zone, Beijing, China). Rat amyloid beta-peptide 1-41 ELISA Kit was purchased from SinoGeneClon Biotech Co., Ltd. The Interleukin-6 ELISA kit was purchased from Glory Science Co, Ltd, Del Rio, TX, USA. Other chemicals and reagents such as 2-thiobarbituric acid, 5, 5'-dithiobis (2-nitrobenzoic acid), nitrate reductase, Griess reagent, and phenylacetate were obtained from Sigma Chemical Co. (St. Louis, MO, U.S.A.).

Plant material and extraction

The flowers of *B. spectabilis* (pink color) were obtained from a local garden in the Giza province (Figure 1). The plant was identified and authenticated by an expert in the Orman garden. The flowers of *B. spectabilis* (100 g) were cut into small pieces, crushed, and boiled in distilled water for 10 min. The decoction was then filtrated, concentrated by evaporation at 60 °C using a rotary evaporator, and stored at 4 °C. Rats were IP treated with *B. spectabilis* flower decoction at doses of 50 or 100 mg/kg. The doses of *B. spectabilis* were chosen based on previous studies that showed neuroprotective effects (27).

Experimental design

Rats were randomly assigned to different experimental groups, six rats each. Group 1 was treated with the vehicle (0.2 ml saline) daily for two months. Group 2 received daily IP injections of B. spectabilis flower decoction at a dose of 100 mg/kg. Group 3 received daily IP injections of AlCl₃ at a dose of 10 mg/ kg for two months. Groups 4 and 5 were administered AlCl₃ (10 mg/kg, IP) daily for two months and were treated with B. spectabilis flower decoction at doses of 50 or 100 mg/kg (IP, daily) during the 2nd month of the study. Morris water maze (WMZ), Y maze, and wire hanging tests were then carried out. By the end of the study, animals were killed by decapitation under light ether anesthesia, their brains were quickly removed out on an ice-cold plate, washed with ice-cold phosphatebuffered saline (7.4), weighed, and stored at -80 °C for



Figure 1. Flowers of Bougainvillea Spectabilis used in the study



the biochemical studies. The tissues were homogenized with 0.1 M phosphate-buffered saline (pH 7.4) to give a final concentration of 10% weight/volume for the biochemical assays.

Biochemical assays

Determination of lipid peroxidation

Lipid peroxidation was determined in brain homogenates by measuring the level of malondial dehyde (MDA) according to Ruiz-Larrea *et al.* (28). In this assay, 2-thiobarbituric acid reacts with MDA at 25 °C to yield a red-colored complex with a peak absorbance at 532 nm.

Determination of nitric oxide

Nitric oxide was determined using the Griess reagent. Nitrate is converted to nitrite with the enzyme nitrate reductase. Nitrite then reacts with the Griess reagent to form a purple azo compound, and its absorbance is measured at 540 nm with a spectrophotometer (29).

Determination of reduced glutathione

Reduced glutathione was determined in brain homogenates according to Ellman (30). Ellman's reagent (DTNB; 5, 5'-dithiobis (2-nitrobenzoic acid)) reacts with the free thiol group of GSH to form 2-nitro-s-mercaptobenzoic acid. The chromophore has a yellow color and is determined with a spectrophotometer at 412 nm.

Determination of paraoxonase-1 activity

The arylesterase activity of the paraoxonase-1 enzyme was determined by the use of phenylacetate as a substrate. In this assay, arylesterase hydrolyzes phenyl acetate forming phenol and the rate of hydrolysis was measured by monitoring the increase in the absorbance at 270 nm at 25 °C with the use of a spectrophotometer. One unit of arylesterase activity is equivalent to 1 μM of phenol formed per minute. Enzyme activity expressed as kU/l is calculated based on the molar extinction coefficient of 1310 M-1 cm-1 for phenol at 270 nm, pH 8.0 and 25 °C (31).

${\it Quantification\ of\ acetyl choline sterase}$

Acetylcholinesterase (AChE) concentration was determined in supernatants using an ELISA kit purchased from NOVA (Bioneovan Co., Ltd., DaXing Industry Zone, Beijing, China) according to the manufacturer's instructions.

Quantification of amyloid A\beta peptide

Rat amyloid beta-peptide 1-42 (Aβ 1-42) ELISA Kit (SinoGeneClon Biotech Co., Ltd) was used according to the manufacturer's instructions.

Quantification of interleukin-6

The concentration of IL-6 in the brain was determined by a double-antibody sandwich enzyme-linked immunosorbent assay (ELISA) kit (Glory Science Co, Ltd, Del Rio, TX, USA) according to the manufacturer's instructions.

Behavioral testing

Water maze test

In order to assess spatial working memory impairment after test compounds, the WMZ test was used (32). The

apparatus consisted of a glass tank, narrowed to 20 cm wide, 40 cm in height, 70 cm in length, and filled to a depth of 21 cm with water maintained at 25 °C. The escape platform was hidden from sight and placed 1 cm below the surface of the water. The time taken for each rat to escape onto the hidden platform was determined with a stopwatch and averaged for three consecutive trials. The cut-off time was 60 sec.

Y-maze test

This test estimates short-term memory. The apparatus is a metallic maze consisting of three arms: 40 cm long, 30 cm high, and 15 cm wide, extending from a central platform at 120°. At the beginning of the test day, each rat was placed in the middle of the maze and was left to explore its arms for 8 min. The sequence of entries into the arms was recorded. The rat with intact memory is expected to explore all of the 3 arms equally without repeating its entries. This is expressed in the form of a spontaneous alternations percentage, which was calculated using the formula [number of alternations/number of entries-2] X 100. The percentage of spontaneous alternation is considered a measure of spatial memory (33).

Wire hanging test

In order to evaluate motor strength, rats were hung by their forelimbs from a steel rod (25 cm long, 0.2 cm in diameter), 0.5 m above the bench. The time each rat could hang suspended from the rod was recorded for three trials with a cut-off time of 180 sec (34).

Histopathological studies

The brain tissues were fixed in a 10% neutral buffered formalin solution, embedded in paraffin, sectioned at a thickness of 5 μ m, and then stained with hematoxylin and eosin (H&E). Sections were photographed and evaluated using a bright-field microscope (Optiphot 2; Nikon, Tokyo, Japan) for histological investigation.

Statistical analysis

Results are presented as mean±SEM. Data were analyzed with analysis of variance (ANOVA) followed by Duncan's multiple range test for group comparisons. The Statistical Package for Social Sciences (SPSS) software (SPSS Inc, USA) was used.

Results

Biochemical results

Effect of Bougainvillea spectabilis decoction on lipid peroxidation

Treatment with only *B. spectabilis* decoction at 100 mg/kg resulted in a significant increase in brain MDA by 33.4% relative to the saline control group (29.94±1.2 vs 22.45±1.1 nmol/g.tissue). AlCl₃ caused significant increase in brain MDA by 47% (33.0±1.5 vs 22.45±1.1 nmol/g.tissue) compared with the saline control. *B. spectabilis* decoction given at doses of 50 or 100 mg/kg to AlCl₃-treated rats significantly decreased brain MDA by 19.1% and 40.0% (26.7±1.38 and 19.8±0.59 vs 33.0±1.5 nmol/g.tissue) compared with the AlCl₃ control group (Figure 2A).

Effect of B. spectabilis decoction on nitric oxide

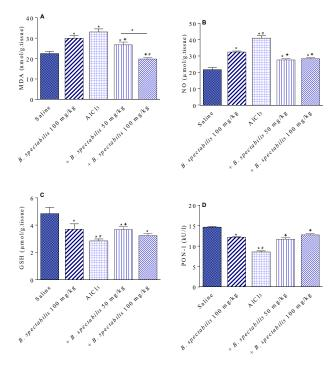

Figure 2. Effects of *Bougainvillea spectabilis* flower decoction on malondialdehyde (MDA), nitric oxide (NO), reduced glutathione (GSH), and paraoxonase-1 (PON-1) in the brain of rats treated with $AlCl_3$. * P<0.05 vs saline and between different groups as shown in the figure. * P<0.05 vs AlCl $_3$ control. * P<0.05 vs flower decoction alone

A significant increase in brain NO content by 49.7% (32.43 \pm 0.63 vs 21.66 \pm 1.41 µmol/g.tissue) was observed in rats given *B. spectabilis* decoction alone at 100 mg/kg. In rats treated with AlCl₃, there was a significant increase in brain NO content by 88.9% (40.92 \pm 1.47 vs 21.66 \pm 1.41 µmol/g.tissue) compared with the saline control group. *B. spectabilis* decoction given at doses of 50 or 100 mg/kg to AlCl₃-treated rats, significantly decreased brain NO by 32.5% and 30.8% (27.6 \pm 0.81 and 28.32 \pm 0.6 vs 40.92 \pm 1.47 µmol/g.tissue), respectively (Figure 2B).

Effect of B. spectabilis decoction on reduced glutathione

B. spectabilis decoction given alone at 100 mg/kg resulted in a significant decrease in brain GSH by 23.8% (3.69±0.4 vs 4.84±0.26 μmol/g.tissue). The level of GSH in the brain of AlCl₃-treated rats showed a significant decrease by 41.3% (2.84±0.13 vs 4.84±0.26 μmol/g.tissue) compared with the saline control group. *B. spectabilis* decoction given at doses of 50 or 100 mg/kg to AlCl₃- treated rats caused significant increase in GSH level by 29.2% and 13.7% (3.67±0.19 and 3.23±0.15 vs 4.84±0.26 μmol/g.tissue) compared with the AlCl₃ control group (Figure 2C).

Effect of B. spectabilis decoction on paraoxonase-1 activity

There was a marked decrease in PON-1 activity by 16.8% in the group treated with *B. spectabilis* decoction alone at 100 mg/kg as compared with the saline control group (12.19 \pm 0.13 vs 14.66 \pm 0.22 kU/l). In AlCl₃-treated rats, a significant decrease in PON-1 by 41.5% was observed as compared with the saline control group (8.58 \pm 0.26 vs 14.66 \pm 0.22 kU/l). *B. spectabilis* decoction, however, given at doses of 50 or 100 mg/kg to AlCl₃-

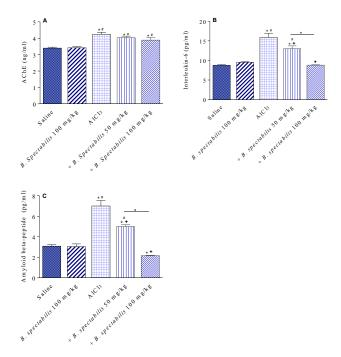

Figure 3. Effects of *Bougainvillea spectabilis* flower decoction on the level of acetylcholinesterase (AChE), interleukin-6, and amyloid Aβ peptide in the brain of rats treated with $AlCl_3$. * P<0.05 vs saline and between different groups as shown in the figure. * P<0.05 vs $AlCl_3$ control. * P<0.05 vs flower decoction alone

treated rats had significant increments in PON-1 activity by 36.4% and 48.7% (11.71 \pm 0.35 and 12.76 \pm 0.3 vs 8.58 \pm 0.26 kU/l) compared with the AlCl₃ control group (Figure 2D).

Effect of B. spectabilis decoction on acetylcholinesterase

In saline-treated rats, *B. spectabilis* decoction given at 100 mg/kg had no significant effect on brain AChE concentration. Following repeated AlCl₃ injections, AChE increased by 25.1% compared with the saline control value (4.24±0.13 vs 3.39±0.06 ng/ml). *B. spectabilis* decoction given at 50 or 100 mg/kg had no significant effect on brain AChE in AlCl₃-treated rats (Figure 3A).

Effect of B. spectabilis decoction on interleukin-6

B. spectabilis decoction given at 100 mg/kg to saline-treated rats had no significant effect on brain IL-6 concentration. IL-6 was significantly increased by 81.8% in AlCl₃-treated rats (15.9±1.0 vs 8.74±0.21 pg/ml). IL-6 decreased by 18.2% and 44.6% in AlCl₃-treated rats given B. spectabilis decoction at 50 or 100 mg/kg compared with the AlCl₃ control group (Figure 3B).

Effect of B. spectabilis decoction on amyloid Aβ peptide

B. spectabilis decoction given at 100 mg/kg to saline-treated rats had no significant effect on brain amyloid Aβ concentration. Repeated administration of $AlCl_3$ caused a significant increase in brain amyloid Aβ by 129.6% compared with the saline control group (7.0±0.53 vs 3.05±0.14 pg/ml). The level of amyloid Aβ in brains of $AlCl_3$ -treated rats was significantly decreased by 28.6% and 69.1% following treatment with *B. spectabilis* decoction at 50 and 100 mg/kg, respectively (Figure 3C).

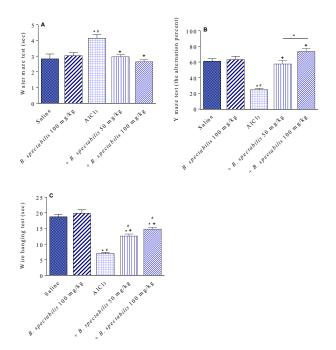

Figure 4. Effects of *Bougainvillea spectabilis* flower decoction on the AlCl3-induced impairments in the wire hanging, water maze, and Y maze tests. *P<0.05 vs saline and between different groups as shown in the figure. *P<0.05 vs AlCl3 control. *P<0.05 vs flower decoction alone

Behavioral testing

Effect of B. spectabilis decoction on memory performance Water maze test

 $B.\ spectabilis$ decoction given alone at 100 mg/kg has no significant effect on the time spent by the mice to reach the platform. The escape latency, however, was_significantly increased by 46.6% (4.15 vs 2.83 sec) in AlCl₃-treated rats compared with the saline control group. Rats treated with AlCl₃ / $B.\ spectabilis$ decoction at 50 or 100 mg/kg showed escape latency times similar to those of the saline control group (Figure 4A).

Y- maze test

B. spectabilis decoction given at 100 mg/kg to saline-treated rats had no significant effect on the spontaneous alternation percentage. In AlCl $_3$ -treated rats, the alternation percentage decreased by 59.8% (24.5±1.7 vs 61.0±3.2 sec). The alternation percentage increased by 134.9% and 208.6% in rats treated with AlCl $_3$ /*B. spectabilis* decoction at 50 and 100 mg/kg compared with the AlCl $_3$ control group (57.5±4.6 and 75.6±3.8 vs 24.5±1.7 sec) (Figure 4B).

Effect of B. spectabilis decoction on motor strength in the wire hanging test

B. spectabilis decoction given alone at 100 mg/kg did not impair the ability of rats in the wire hanging test. Compared with the saline control group, repeated injections of $AlCl_3$ caused a significant decrease in the time the mouse spent in the wire-hanging test by 62.3% (7.05 \pm 0.31 vs 18.72 \pm 0.81 sec). Rats treated with $AlCl_3/B$. *spectabilis* decoction at 50 or 100 mg/kg exhibited significant increases in the hanging time by 78.6% and 110%, respectively, compared with the $AlCl_3$

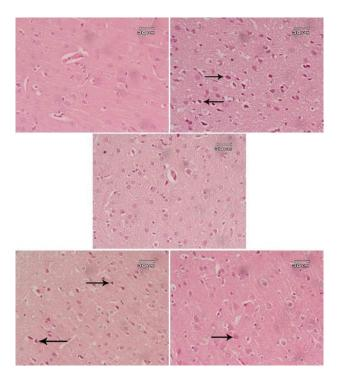

Figure 5. Photomicrographs of Hx & E stained cerebral cortex area from (A) Saline control showing normal structure. (B) AlCl₃ only showing many small deeply stained neurons (arrow) denoting a degree of degeneration. (C) *Bougainvillea spectabilis* flower decoction (100 mg/kg) showing a close to normal structure. (D) AlCl₃+B. *spectabilis* flower decoction (50 mg/kg) showing some small deeply stained neurons (arrow). (E) AlCl₃+B. *spectabilis* flower decoction (100 mg/kg) showing that most neurons are normal in size and shape. Some cells are normal in size, but slightly deeper in color than normal (arrow)

control group (12.59 \pm 0.64 and 14.80 \pm 0.50 vs 7.05 \pm 0.31 sec) (Figure 4C).

Histopathological results

Rats treated with saline showed normal structure of the cerebral cortex (Figure 5A), hippocampus (Figure 6A), and substantia nigra (Figure 7A). AlCl₃ had neurotoxic effects; many neurons appeared smaller in size than normal and deeply stained (Figures 5B, 6B & 7B). Administration of *B. spectabilis* flower decoction alone at 100 mg/kg was very safe as the cerebral cortex, hippocampus, and substantia nigra were close to normal (Figures 5C, 6C & 7C). Rats subjected to AlCl₃ and treated with the flower decoction demonstrated dosedependent ameliorating effects on the damage induced by AlCl₃ in these areas of the brain tissue (Figures 5D-E, 6D-5E, & 7D-E).

Discussion

This study aimed to investigate the therapeutic potential of *B. Spectabilis* flower decoction in an AlCl₃-induced Alzheimer model in rats. Our results indicate that *B. spectabilis* decoction given to AlCl₃-treated rats exerted anti-oxidant activity. *B. spectabilis* decoction markedly alleviated the increase in brain MDA and NO. It also increased GSH content and restored PON-1 activity. Additionally, *B. spectabilis* decoction decreased brain IL-6 or amyloid Aβ concentrations, normalized the behavioral/motor and memory deficits, and afforded

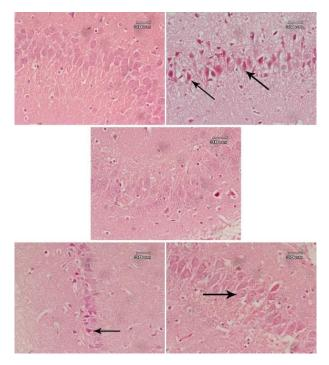

Figure 6. Photomicrographs of Hx & E stained hippocampus area from (A) Saline control showing normal neurons arranged in a band. (B) AlCl₃ only showing most of the cells are small and deeply stained (arrow). (C) *Bougainvillea spectabilis* flower decoction (100 mg/kg) showing a close to normal structure. (D) AlCl₃+B. *spectabilis* flower decoction (50 mg/kg) showing a decrease in thickness of the area, most of the neurons are still smaller in size, some of them are deeply stained (arrow). (E) AlCl₃+B. *spectabilis* flower decoction (100 mg/kg) showing that most neurons are normalized showing large vesicular nuclei (arrow). An increase in thickness of this area is also observed

neuroprotection.

In this study, there was a significant increase in MDA levels in the brain of AlCl₃-treated rats, which is suggestive of increased generation of ROS with a consequent attack on polyunsaturated fatty acids. Moreover, the GSH levels of the brain were also decreased following AlCl₂. In brain tissue, glutathione (γ-L-glutamyl-L-cysteinylglycine) is the most abundant anti-oxidant that plays an important role in keeping the redox balance within the cell by shuttling between its reduced (GSH) and oxidized form (glutathione disulfide or GSSG). Glutathione also acts as a direct scavenger of superoxide, nitric oxide, hydroxyl radical, and peroxynitrite (35). The mechanism of Al-induced neurotoxicity involves oxidative stress (36). Studies showed that rodents treated with Al salts exhibited significantly increased brain lipid peroxidation and decreased anti-oxidants such as GSH, catalase, and superoxide dismutase activities (20, 37). Because Al has a fixed oxidation number, the metal cannot participate in redox reactions. Nevertheless, tissue oxidative stress induced by Al3+ is an indirect consequence of the displacement of iron from its binding sites. This would result in iron-mediated redox reactions, generation of ROS, and oxidative tissue damage (38). Studies showed that in liposomes and rat caudate/putamen homogenates, Al3+ stimulated lipid peroxidation initiated by melanin. This prooxidant effect of Al3+ might involve an interaction with superoxide (0,2) ') derived from melanin autoxidation (39). The binding of Al3+ by O2- might also result in the formation of the

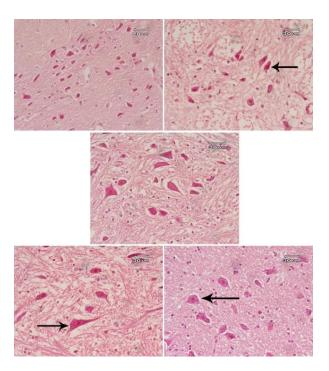

Figure 7. Photomicrographs of Hx & E stained sections of the substantia nigra from (A) Saline control showing the pigmented neurons scattered in this area of the brain. (B) AlCl₃ only showing a remarkable decrease in size and number of pigmented neurons (arrow). (C) *Bougainvillea spectabilis* flower decoction (100 mg/kg) showing a close to normal structure. (D) AlCl₃+B. spectabilis flower decoction (50 mg/kg) showing only a few pigmented neurons that regain their size (arrow). A decrease in the number of pigmented cells is still noticed. (E) AlCl₃+B. spectabilis flower decoction (100 mg/kg) showing that many neurons are normal in size (arrow). An increase in the number of pigmented cells is also observed

oxidant aluminum superoxide semi-reduced radical ion (Al O₂²⁺⁺) (36). Our results showed that *B. spectabilis* flower decoction was able to inhibit lipid peroxidation and increase GSH levels in the brain of AlCl₃-treated rats. This suggests that the neuroprotective effect of *B. spectabilis* decoction against AlCl₃ neurotoxicity involves an anti-oxidant activity.

We demonstrated that the NO content in the brain of rats was markedly increased after Al3+, suggesting a possible role for nitric oxide in the neuronal damage induced by Al3+. Other studies have shown that AlCl3 caused a significant increase in NO level and increased expression of inducible NO synthase (iNOS) in the brain of rodents (17, 20). Moreover, it has been reported that specific inhibitors of either inducible or neuronal NO synthase were able to decrease oxidative stress and neuronal damage induced by AlCl₃ (40). Nitric oxide produced in excessive amounts during inflammatory or toxic conditions causes neuronal degeneration. The mechanism is largely thought to be due to the formation of the strong oxidant peroxynitrite by the reaction of NO and 0, • (41). Here we showed that the B. spectabilis flower decoction given to AlCl₃-treated rats alleviated the increase in brain NO. This suggests that B. spectabilis decoction prevents AlCl₃-induced neurotoxicity, at least in part, through an inhibitory action on NO generation.

Our results also showed marked decreases in PON-1 activity in the brains of AlCl₃-treated rats, which is in agreement with previous studies (17, 20). Recent



studies have shown that PON-1 activity declines in several neurodegenerative and neurological disorders. This suggested an important role for the enzyme in protecting neurons from oxidative stress (42). Because PON1 has important anti-oxidant and anti-inflammatory activities (43), the decline in its activity would render neuronal cells more susceptible to oxidative stress and inflammatory events, resulting in neurodegeneration. In the present study, treatment with *B. spectabilis* decoction was shown to restore PON-1 activity in the brain of AlCl₃-treated rats. PON-1 activity is by inhibited oxidative stress (44). It is thus possible that the *B. spectabilis* decoction-induced increase in PON-1 activity is due to a lower level of oxidative stress.

One of the most important neuropathological findings in the brain of patients with Alzheimer's disease is the accumulation of AB amyloid deposits in senile plaques that results from the abnormal processing of the amyloid precursor protein. These amyloid deposits initiate a cascade of oxidative and inflammatory events, ultimately leading to neuronal cell death (8, 9). In this study, the level of soluble Aβ peptides was significantly increased in the brain of AlCl₂-treated rats compared with controls. Other studies have shown amyloid deposition in neurons in brain sections stained with Congo red from AlCl₃-treated rats (17). In this work, we showed that B. spectabilis flower decoction was able to mitigate the increase in A\beta peptides. B. spectabilis decoction may inhibit the production and/or increase the degradation of AB peptides. In this context, it is worthy to mention that several studies indicated an anti-amyloidogenic activity for a number of flavonoids such as tannic acid, curcumin, and grape seed-derived polyphenols, preventing AB oligomerization and reducing Aβ production (45, 46).

Our findings also showed increased AChE in the brains of AlCl₂-treated rats. Al-induced cholinergic neurotoxicity is well established (47). Rats treated with AlCl₂ (1 mg/ kg, intravenously) exhibited increased AChE activity in caudate and decreased choline acetyltransferase in the basal forebrain and hippocampus (48). Other studies showed a marked increase of AChE activity in the brains and serums of rats given repeated IP injections of AlCl₃ (10 mg/kg) for 6-8 weeks (17, 20). Rats treated with AlCl₂ (10 mg/kg) for 12 weeks also showed increased AChE activity in their cerebral cortex and hippocampus (19). Moreover, an increase in AChE activity in different brain regions was observed after chronic administration of a low dose of AlCl₂ in rats (49). In the present study, B. spectabilis decoction showed no significant effect on brain AChE in AlCl₂-treated rats.

The present study also examined the effect of *B. spectabilis* flower decoction on motor/neurological alterations and memory following AlCl₃ administration. Consistent with previous studies (20), AlCl₃ resulted in impaired memory performance indicated by the increase in latency to escape to a hidden platform in the WMZ test and a decrease in the spontaneous alternation percentage in the Y-maze test. The impairment of spatial and working memory could be due to a decrease in acetylcholine levels in the cortex. Rats treated with AlCl₃ also showed significant decreases in their grip power as evidenced by a shorter time to hang suspended from a

steel rod as compared with saline controls. We found that $\mathit{B. spectabilis}$ decoction normalized the memory deficits and grip weakness induced by $AlCl_3$. It is suggested that the observed improvements in memory performance and motor strength by $\mathit{B. spectabilis}$ decoction are the results of decreased brain inflammation (Il-6), oxidative stress, and $A\beta$ peptide load.

In our study, we investigated the therapeutic effect of B. spectabilis flower decoction on brain oxidative stress, inflammation, neurodegeneration, amyloid AB accumulation, and on behavioral/motor and memory deficits induced by administering AlCl₂ to rats for two months. B. spectabilis decoction given at 100 mg/kg to saline-treated rats by itself induced an increased brain lipid peroxidation, NO along with decreased GSH level, indicative of increased oxidative stress, but with no histologic evidence of brain injury. B. spectabilis decoction alone had no effect on brain AChE, IL-6, amyloid Aß concentration, motor strength, and impaired memory performance in saline-treated rats. However, B. spectabilis decoction given to rats that had been treated with AlCl₂ for two months exerted anti-oxidant activity, markedly alleviating the increase in brain MDA and NO and depletion of GSH. B. spectabilis also markedly decreased IL-6 and brain amyloid Aβ concentrations. The effect of *B. spectabilis* on amyloid Aβ in the brains of AlCl₂-treated rats is an intriguing observation and could be the result of decreased oxidative stress and neuroinflammation. Moreover, the decoction normalized behavioral/motor and memory deficits and afforded neuroprotection against AlCl₂-induced neuronal damage. Our results, however, showed that B. spectabilis decoction had no significant effect on AChE in the brain of AlCl₂-treated rats. *B. spectabilis* decoction alone thus showed pro-oxidant properties, but in the presence of oxidative stress, it exerted anti-oxidant effects. These results are in a major part in agreement with previous studies using methanolic/water extract of the B. spectabilis flower. In these studies, B. spectabilis flower extracts were shown to decrease brain lipid peroxidation, exert an antiapoptotic effect, decreasing the number of positively stained neurons with anticaspase-3 antibody, and protecting against neuronal damage evoked by rotenone in rat brains. In absence of rotenone, the extracts, however, showed evidence of increased brain oxidative stress (27). Bougainvillea flowers contain several phenolic compounds such as gallic, ferulic, protocatechuic, chlorogenic, and caffeic acids and flavonoids including quercetin, myricetin, kaempferol, apigenin, and rutin (24). Studies indicated that these phenolics and flavonoids are important health maintaining compounds by virtue of their anti-oxidant activities that include direct scavenging of ROS, chelation of transition metal ions Fe⁺, Cu⁺, and regeneration of cell membrane anti-oxidants, e.g., vitamin E (50). These compounds, however, can be pro-oxidants at high concentrations or under certain circumstances (50, 51). This effect involves the generation of polyphenolic phenoxy radicals (52, 53). It has been suggested that dietary pro-oxidants, such as phytochemicals and fatty acids, increase ROS just to activate the transcription factor, nuclear factor, erythroid-2 related factor 2 (Nrf2), and heat shock factor, thereby, increasing the levels of



anti-oxidant enzymes and heat shock proteins which protect against ROS. Thus, flavonoids with the potential to generate oxidative stress induce electrophilic-responsive elements and via activation of Nrf2 induce the expression of anti-oxidant enzymes that protect against oxidative stress (54).

Conclusion

In summary, the present study indicated for the first time that B. spectabilis flower decoction was able to reduce brain oxidative stress, IL-6, and the accumulation of amyloid $A\beta$ in the $AlCl_3$ -induced model of Alzheimer's disease in rats. Moreover, B. spectabilis flower decoction restored memory and motor impairment and afforded histological neuroprotection. Our findings suggest that B. spectabilis flower decoction could be a possible therapy in the prevention and/or treatment of Alzheimer's disease.

<u>Acknowledgment</u>

This work was not supported by research grants.

Conflicts of Interest

The authors declare no conflicts of interest.

Authors' Contributions

OMEAS: Study conception and design and data analysis; MESES: preparation of plant material, performed experiments and data analysis; ERY: biochemical analysis; NS: histopathological studies and interpretation; OMEAS, MESES, ERY, NS: manuscript preparation, revision and final approval of the version to be published.

References

- 1. Cummings J, Aisen PS, DuBois B, Frölich L, Jack Jr CR, Jones RW, *et al.* Drug development in Alzheimer's disease: The path to 2025. Alzheimers Res Ther 2016; 8:39.
- 2. Harrington CR. The aetiology of Alzheimer's disease: Diverse routes into a common tau pathway. In Aluminium and Alzheimer's disease: The science that describes the link. (Exley C, ed) 2001, pp 97-132, Elsevier Science BV.
- 3. Bird TD. Genetic aspects of Alzheimer disease. Genet Med 2008: 10:231-239.
- 4. Khachaturian ZS. Diagnosis of Alzheimer's disease. Arch Neurol 1985; 42: 1097-1105.
- 5. Abdel-Salam OME. Stem cell therapy for Alzheimer's disease. CNS Neurol Disord Drug Targets 2011; 10: 459-485.
- 6. Castellani RJ, Lee HG, Zhu X, Nunomura A, Perry G. Neuropathology of Alzheimer disease: Pathognomonic but not pathogenic. Acta Neuropathol 2006; 111: 503-509.
- 7. Rajmohan R, Reddy PH. Amyloid beta and phosphorylated tau accumulations cause abnormalities at synapses of Alzheimer's disease neurons. J Alzheimer's Dis 2017; 57: 975-999.
- 8. Haass C, Selkoe DJ. Soluble protein oligomers in neurodegeneration: Lessons from the Alzheimer's amyloid beta-peptide. Nat Rev Mol Cell Biol 2007; 8:101–112.
- 9. Whitehouse PJY, Price DL, Struble RG, Clark AW, Coyle JT, DeLong MR. Alzheimer's disease and senile dementia: Loss of neurons in the basal forebrain. Science 1982; 215: 1237-1239. 10.0'Brien JT, Holmes C, Jones M, Jones R, Livingston G, McKeith I, et al. Clinical practice with anti-dementia drugs: A revised (third) consensus statement from the British Association for Psychopharmacology. J Psychopharmacol 2017; 31:147-168.
- 11. Walton JR. An aluminum-based rat model for Alzheimer's

- disease exhibits oxidative damage, inhibition of PP2A activity, hyperphosphorylated tau, and granulovacuolar degeneration. Inorg Biochem 2007; 101: 1275-1284.
- 12. Exley C, Clarkson E. Aluminium in human brain tissue from donors without neurodegenerative disease: A comparison with Alzheimer's disease, multiple sclerosis and autism. Sci Rep 2020; 10:7770.
- 13. Foster HD. How aluminum causes Alzheimer's Disease: The implications for prevention and treatment of Foster's multiple antagonist hypothesis. J Orthomolec Med 2000; 15: 21-51.
- 14. Yumoto S, Kakimi S, Ohsaki A, Ishikawa A. Demonstration of aluminum in amyloid fibers in the cores of senile plaques in the brains of patients with Alzheimer's disease. J Inorg Biochem 2009; 103:1579-1584.
- 15. Walton JR, Wang MX. APP expression, distribution and accumulation are altered by aluminum in a rodent model for Alzheimer's disease. J Inorg Biochem 2009; 103:1548–1554.
- 16. Rodella LF, Ricci F, Borsani E, Stacchiotti A, Foglio E. Aluminium exposure induces Alzheimer's disease-like histopathological alterations in mouse brain. Histol Histopathol 2008; 23: 433-439.
- 17. Abdel-Salam OME, Hamdy SM, Seadawy SAM, Galal AF, Abouelfadl DM, Atrees SS. Effect of piracetam, vincamine, vinpocetine, and donepezil on oxidative stress and neurodegeneration induced by aluminum chloride in rats. Comp Clin Pathol 2016; 25: 305–318.
- 18. Śhawa CA, Petrikc MS. Aluminum hydroxide injections lead to motor deficits and motor neuron degeneration. J Inorg Biochem 2009; 103: 1555.
- 19. Yang WN, Han H, Hu XD, Feng GF, Qian YH. The effects of perindopril on cognitive impairment induced by d-galactose and aluminum trichloride via inhibition of acetylcholinesterase activity and oxidative stress. Pharmacol Biochem Behav 2003; 114–115:31–36.
- 20. Abdel-Salam OME, Youness ER, Morsy FA, Mahfouz MM, Kenawy SA. Study of the effect of antidepressant drugs and donepezil on aluminum-induced memory impairment and biochemical alterations in rats. Comp Clin Pathol 2015; 24: 847-860.
- 21. Massoulie J, Sussman J, Bon S, Silman I. Structure and functions of acetylcholinesterase and butyrylcholinesterase. Prog Brain Res 1993; 98:139–146.
- 22. Kawahara M. Effects of aluminum on the nervous system and its possible link with neurodegenerative diseases. J Alzheimer's Dis 2005; 8:171–182.
- 23. Golby EV. History of Bougainvillea in Florida. In: Edwin AM, Editor. Flowering vines of the world: An Encyclopedia of Climbing Plants. Hearthside Press Inc., Publishers, New York; 1970. p. 138-145.
- 24. Abarca-Vargas R, Petricevich VL. Bougainvillea Genus: A review on phytochemistry, pharmacology, and toxicology. Evid Based Complement Alternat Med 2018; 2018:9070927.
- 25. Mandal G, Chatterjee C, Chatterjee M. Evaluation of antiinflammatory activity of methanolic extract of leaves of *Bougainvillea spectabilis* in experimental animal models. Pharmacogn Res 2015; 7: 18-22.
- 26. Chauhan P, Mahajan S, Kulshrestha A, Shrivastava S, Sharma B, Goswamy HM, *et al. Bougainvillea spectabilis* exhibits antihyperglycemic and anti-oxidant activities in experimental diabetes. J Evid Based Complem Altern Med 2016; 21: 177-185.
- 27. Abdel-Salam OME, Youness ER, Ahmed NA, El-Toumy SA, Souleman AMA, Shaffie N. *Bougainvillea spectabilis* flowers extract protects against the rotenone-induced toxicity. Asian Pac J Trop Med 2017; 10:478-490.
- 28. Ruiz-Larrea MB, Leal AM, Liza M, Lacort M, de Groot H. Anti-oxidant effects of estradiol and 2-hydroxyestradiol on iron-induced lipid peroxidation of rat liver microsomes. Steroids 1994; 59: 383-388.
- 28. Archer S. Measurement of nitric oxide in biological models.



- FASEB J 1997; 7: 340-360.
- 30. Ellman GL. Tissue sulfhydryl groups. Arch Biochem Biophys 1959; 82: 70-77.
- 31. Haagen L, Brock A. A new automated method for phenotyping arylesterase (EC 3.1.1.2) based upon inhibition of enzymatic hydrolysis of 4-nitrophenyl acetate by phenyl acetate. Eur J Clin Chem Clin Biochem 1992; 30: 391-395.
- 32. Morris R. Developments of a water-maze procedure for studying spatial learning in the rat. J Neurosci Methods 1984; 11: 47-60.
- 33. Arai K, Matsuki N, Ikegaya Y, Nishiyama N. Deterioration of spatial learning performances in lipopolysaccharide-treated mice. Jpn J Pharmacol 2001; 87: 195-201.
- 34. Crawley JN. What's wrong with my mouse? Behavioral phenotyping of transgenic and knockout mice. 2^{nd} ed. Hoboken: Wiley; 2017
- 35. Wu G, Fang YZ, Yang S, Lupton JR, Turner ND. Glutathione metabolism and its implications for health. J Nutr 2004; 134: 489–492
- 36. Exley C. The pro-oxidant activity of aluminum. Free Radic Biol Med 2004; 36:380–387.
- 37. Li HQ, Ip SP, Zheng GQ, Xian YF, Lin ZX. Isorhynchophylline alleviates learning and memory impairments induced by aluminum chloride in mice. Chin Med 2018; 13:29
- 38. Gutteridge JM, Quinlan GJ, Clark I, Halliwell B. Aluminium salts accelerate peroxidation of membrane lipids stimulated by iron salts. Biochim Biophys Acta 1985; 835: 441-447.
- 39. Meglio L, Oteiza PI. Aluminum enhances melanin-induced lipid peroxidation. Neurochemical Res 1999; 24: 1001-1008.
- 40. Stevanović ID, Jovanović MD, Čolić M, Jelenkovic A, Bokonjić D. Nitric oxide synthase inhibitors protect cholinergic neurons against AlCl₃ excitotoxicity in the rat brain. Brain Res Bull 2010; 81: 641-646.
- 41. Pacher P, Beckman JS, Liaudet L. Nitric oxide and peroxynitrite in health and disease. Physiol Rev 2007; 87:315-424
- 42. Menini T, Gugliucci A. Paraoxonase 1 in neurological disorders. Redox Rep 2014; 19:49–58.
- 43. Furlong CE, Marsillach J, Jarvika GP, Costa LG. Paraoxonases-1, -2 and -3: What are their Functions? Chem

- Biol Interact 2016; 259:51-62.
- 44. Nguyen SD, Sok DE. Preferential inhibition of paraoxonase activity of human paraoxonase 1 by negatively charged lipids. J Lipid Res 2004; 45:2211-2220.
- 45. Yang F, Lim GP, Begum AN, Ubeda OJ, Simmons MR, Ambegaokar SS, *et al.* Curcumin inhibits formation of amyloid beta oligomers and fibrils, binds plaques, and reduces amyloid in vivo. J Biol Chem 2005; 280: 5892–5901.
- 46. Mori T, Rezai-Zadeh K, Koyama N, Arendash GW, Yamaguchi H, Kakuda N, *et al.* Tannic acid is a natural β -secretase inhibitor that prevents cognitive impairment and mitigates Alzheimerlike pathology in transgenic mice. J Biol Chem 2012; 287:6912-6927.
- 47. Auld DS, Kornecook TJ, Bastianetto S, Quirion R. Alzheimer's disease and the basal forebrain cholinergic system: Relations to beta-amyloid peptides, cognition, and treatment strategies. Prog Neurobiol 2002; 68:209-245.
- 48. Peng JH, Xu ZC, Xu ZX, Parker Jr JC, Friedlander ER, Tang JP, *et al.* Aluminum-induced acute cholinergic neurotoxicity in rat. Mol Chem Neuropathol 1992; 17:79-89.
- 49. Kaizer RR, Corrêa MC, Gris LRS, da Rosa CS, Bohrer D, Morsch VM, *et al*. Effect of long-term exposure to aluminum on the acetylcholinesterase activity in the central nervous system and erythrocytes. Neurochem Res 2008; 33:2294-2301.
- 50. Decker EA. Phenolics: Prooxidants or anti-oxidants? Nutr Rev 1997; 55:396-298.
- 51. Alink GM, Awad HM, Boersma MG, Cnubben NHP, De Haan L, Koeman JH, *et al.* The pro-oxidant chemistry of the natural anti-oxidants vitamin C, vitamin E, carotenoids and flavonoids. Environ Toxicol Pharmacol 2002; 11: 321-333.
- 52. Chan TS. Simultaneous detection of the anti-oxidant and pro-oxidant activity of dietary polyphenolics in a peroxidase system. Free Radical Research 2003; 37: 787-794.
- 53. de Roos B, Duthie GG. Role of dietary pro-oxidants in the maintenance of health and resilience to oxidative stress. Mol Nutr Food Res 2015; 59:1229-1248.
- 54. Lee-Hilz YY, Boerboom AM, Westphal AH, Berkel WJ, Aarts JM, Rietjens IM. Pro-oxidant activity of flavonoids induces EpRE-mediated gene expression. Chem Res Toxicol 2006; 19:1499-1505.